

January 2026

M	5	12	19	26	
T	6	13	20	27	
W	7	14	21	28	
T	1	8	15	22	29
F	2	9	16	23	30
S	3	10	17	24	31
S	4	11	18	25	

Figure 13: Histological section of cylindroma showing numerous tumor islands molded into each other giving a "jigsaw puzzle" appearance (H and E,

Propysalic[®] NF

CLONATE[®]-F

January

2026

Mon	Tue	Wed	Thu	Fri	Sat	Sun
			1 New Year	2	3	4
5	6	7	8	9	10	11
12	13	14 Makar Sankranti / Pongal	15	16	17	18
19	20	21	22	23	24 National Girl Child Day	25
26 Republic Day	27	28	29	30	31	



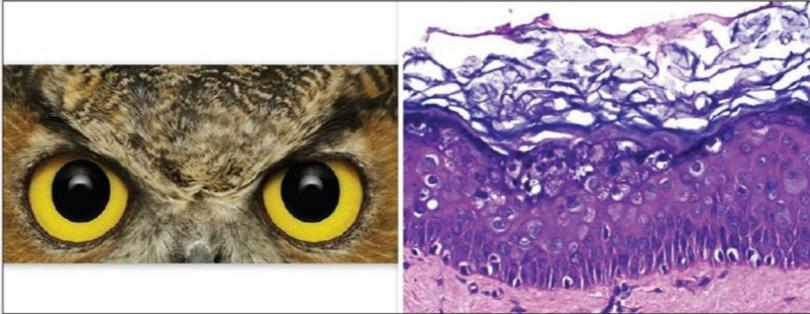

February 2026

M	2	9	16	23
T	3	10	17	24
W	4	11	18	25
T	5	12	19	26
F	6	13	20	27
S	7	14	21	28
S	1	8	15	22

Figure 16: Histopathology of verruca plana showing the typical cytopathic effect on keratinocytes called as koilocytes having a perinuclear halo referred to as "owl-eye appearance" (H

Propysalic[®] NF

CLONATE[®]-F

February

2026

Mon	Tue	Wed	Thu	Fri	Sat	Sun
						1
2	3	4	5	6	7	8
9	10	11	12	13	14	15
						Maha Shivaratri
16	17	18	19	20	21	22
23	24	25	26	27	28	



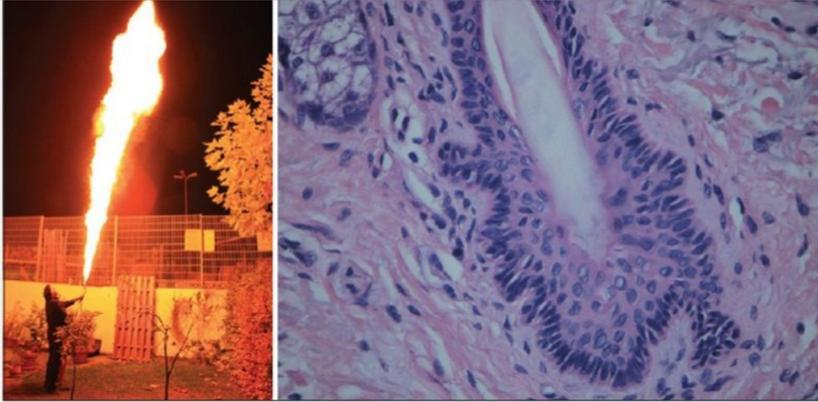

March 2026

M	30	2	9	16	23
T	31	3	10	17	24
W		4	11	18	25
T		5	12	19	26
F		6	13	20	27
S		7	14	21	28
S	1	8	15	22	29

Figure 11: Vertical section from scalp biopsy showing telogen hair lined with eosinophilic trichilemmal keratin giving "flame thrower" appearance (H and E,

Propysalic[®] NF

CLONATE[®]-F

March

2026

Mon	Tue	Wed	Thu	Fri	Sat	Sun
30	31 Mahavir Jayanti					1
2	3 Holika Dahan	4 Holi	5	6	7	8 International Women's Day
9	10	11	12	13	14	15
16	17	18	19 Ugadi / Gudi Padwa	20 Eid-ul-Fitr (Ramzan Id)*	21	22
23	24	25	26	27 Rama Navami	28	29

*Tentative date for Eid festivals.



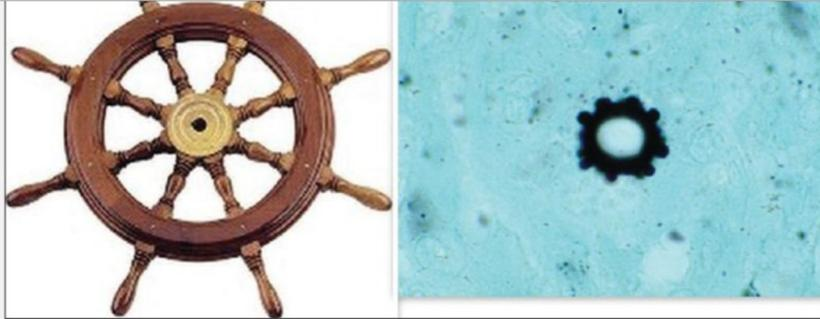

April 2026

M	6	13	20	27	
T	7	14	21	28	
W	1	8	15	22	29
T	2	9	16	23	30
F	3	10	17	24	
S	4	11	18	25	
S	5	12	19	26	

Figure 14: Gomori methenamine silver stain showing the tissue phase of paracoccidioidomycosis resembling the so-called "Mariner's pilot wheel" appearance ($\times 1000$)

Propysalic[®] NF

CLONATE[®]-F

April

2026

Mon	Tue	Wed	Thu	Fri	Sat	Sun
		1	2	3 Good Friday	4	5
6	7 World Health Day	8	9	10	11	12
13	14	15	16	17	18	19
20	21	22	23	24	25	26
27	28	29	30			

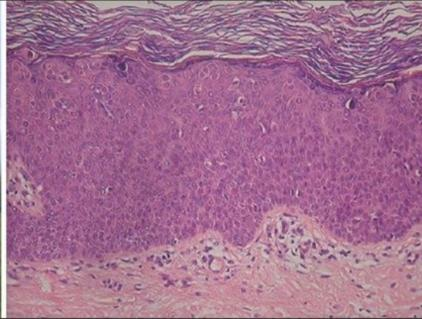

Figure 28: Haphazard orientation of keratinocytes seen in Bowen's disease commonly referred to as "windblown" appearance of dysplastic cells (H and E, ×100)

May 2026

M	4	11	18	25	
T	5	12	19	26	
W	6	13	20	27	
T	7	14	21	28	
F	1	8	15	22	29
S	2	9	16	23	30
S	3	10	17	24	31

Propysalic[®] NF

CLONATE[®]-F

May

2026

Mon	Tue	Wed	Thu	Fri	Sat	Sun
				1 Labour Day / Maharashtra Day	2	3
4	5	6	7	8	9	10 Mother's Day
11	12 International Nurses Day	13	14	15	16	17
18	19	20	21	22	23	24
25	26	27	28	29	30	31



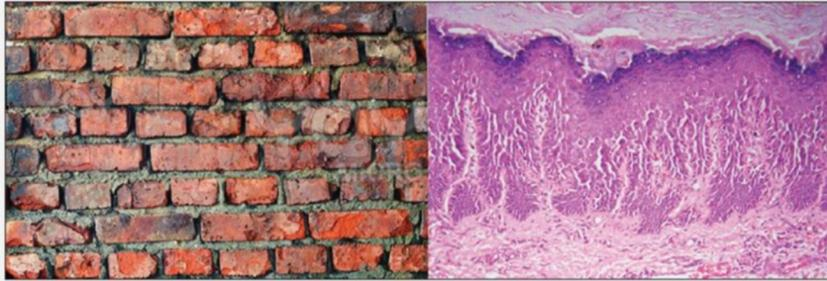

June 2026

M	1	8	15	22	29
T	2	9	16	23	30
W	3	10	17	24	
T	4	11	18	25	
F	5	12	19	26	
S	6	13	20	27	
S	7	14	21	28	

Figure 9: Biopsy from a representative lesion of Hailey-Hailey disease showing partial acantholytic dyskeratosis giving the whole epidermis a "dilapidated brick wall resemblance" (H and E, ×100)

Propysalic[®] NF

CLONATE[®]-F

June

2026

Mon	Tue	Wed	Thu	Fri	Sat	Sun
1	2	3	4	5	6	7
8	9	10	11	12	13	14
15	16	17	18	19	20	21
22	23	24	25	26	27	28
29	30					

International Yoga Day

Muharram / Ashura*

Eid-ul-Adha (Bakri Id)*

*Tentative date for Eid festivals.

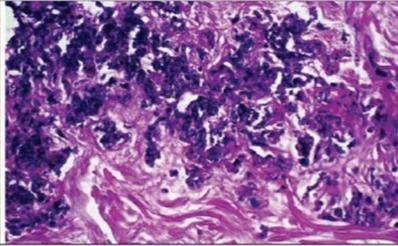

Figure 19: Biopsy from a papular lesion of pseudoxanthoma elasticum showing fragmented and calcified elastic fibers forming a tangled mass resembling woolen threads, the so-called "ravelled wool appearance" (H and E, ×200)

July 2026

M	6	13	20	27	
T	7	14	21	28	
W	1	8	15	22	29
T	2	9	16	23	30
F	3	10	17	24	31
S	4	11	18	25	
S	5	12	19	26	

Propysalic[®] NF

CLONATE[®]-F

July

2026

Mon	Tue	Wed	Thu	Fri	Sat	Sun
		1 National doctor's day	2	3	4	5
6	7	8	9	10	11	12
13	14	15	16	17	18	19
20	21	22	23	24	25	26
27	28	29	30	31		



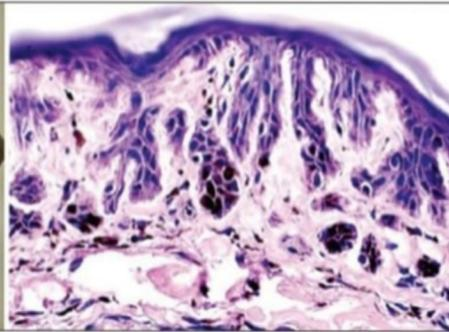

August 2026

M	31	3	10	17	24
T		4	11	18	25
W		5	12	19	26
T		6	13	20	27
F		7	14	21	28
S	1	8	15	22	29
S	2	9	16	23	30

Figure 1: Rete ridges showing antler-like
wngrowth with pigmentation at the ti
a case of Dowling Degos disease (H
d E, x40)

Propysalic[®] NF

CLONATE[®]-F

August

2026

Mon	Tue	Wed	Thu	Fri	Sat	Sun
31					1	2
3	4	5	6	7	8	9
10	11	12	13	14	15 Independence Day	16
17	18	19	20	21	22	23
24	25 Onam	26	27	28 Raksha Bandhan	29	30



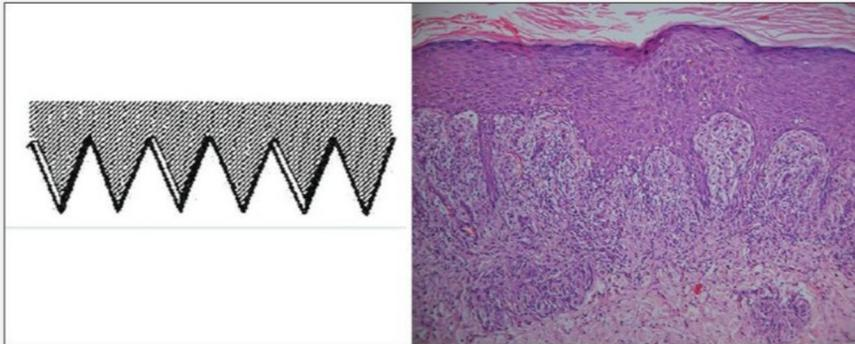

September 2026

M	7	14	21	28	
T	1	8	15	22	29
W	2	9	16	23	30
T	3	10	17	24	
F	4	11	18	25	
S	5	12	19	26	
S	6	13	20	27	

Figure 20: Histology of a papule of lichen planus showing the typical saw tooth morphology of rete ridges (H and E, $\times 100$)

Propysalic[®] NF

CLONATE[®]-F

September

2026

Mon	Tue	Wed	Thu	Fri	Sat	Sun
	1	2	3	4 Janmashtami	5	6
7	8	9	10	11	12	13
14 Ganesh Chaturthi	15	16	17	18	19	20
21	22	23	24	25	26	27
28	29	30				

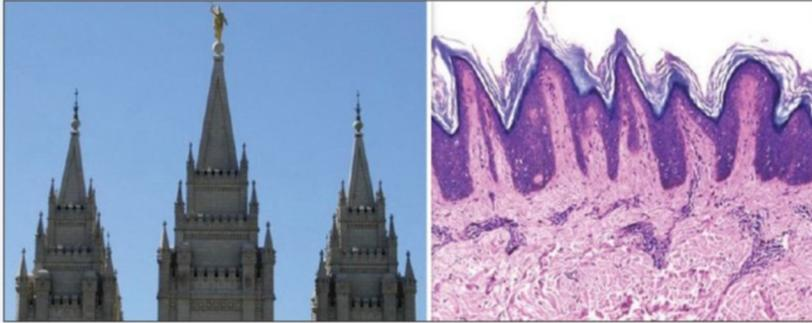

Figure 6: Biopsy from a seborrheic keratosis showing hyperkeratosis along with papillomatosis resembling the epidermal changes as "church spire" (H and E, ×40)

October 2026

M	5	12	19	26	
T	6	13	20	27	
W	7	14	21	28	
T	1	8	15	22	29
F	2	9	16	23	30
S	3	10	17	24	31
S	4	11	18	25	

Propysalic[®] NF

CLONATE[®]-F

October

2026

Mon	Tue	Wed	Thu	Fri	Sat	Sun
			1	2 Gandhi Jayanti	3	4
5	6	7	8	9	10	11
12	13	14	15	16	17	18
19	20 Dussehra / Dasara & World's Osteoporosis Day	21	22	23	24	25
26	27	28	29	30	31	



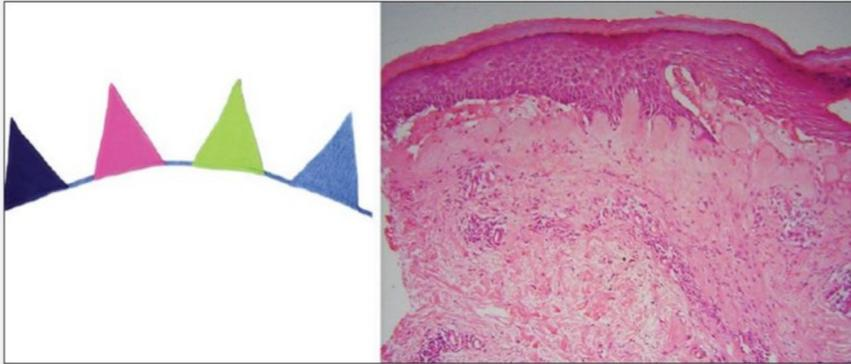

November 2026

M	30	2	9	16	23
T		3	10	17	24
W		4	11	18	25
T		5	12	19	26
F		6	13	20	27
S		7	14	21	28
S	1	8	15	22	29

Figure 10: Biopsy from a blister in a case of porphyria showing subepidermal blister along with festooning of dermal papillae (×100)

Propysalic[®] NF

CLONATE[®]-F

November

2026

Mon	Tue	Wed	Thu	Fri	Sat	Sun
30						1
2	3	4	5	6	7	8 Diwali / Deepavali
9	10	11	12	13	14	15
16	17	18	19	20	21	22
23	24 Guru Nanak Jayanti	25	26	27	28	29



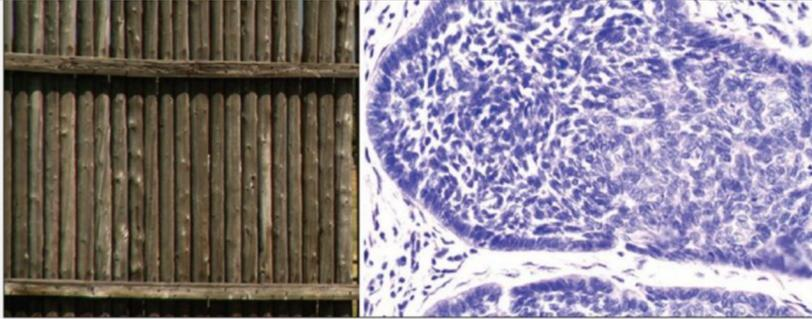

December 2026

M		7	14	21	28
T	1	8	15	22	29
W	2	9	16	23	30
T	3	10	17	24	31
F	4	11	18	25	
S	5	12	19	26	
S	6	13	20	27	

Figure 17: Specimen obtained from nodular basal cell carcinoma showing the classical arrangement of peripheral basaloid cells in a palisading configuration (H and E, ×200)

Propysalic[®] NF

CLONATE[®]-F

December

2026

Mon	Tue	Wed	Thu	Fri	Sat	Sun
	1	2	3	4	5	6
7	8	9	10	11	12	13
14	15	16	17	18	19	20
21	22	23	24	25	26	27
				Christmas		
28	29	30	31			
			New Year's Eve			